



Bodypacker



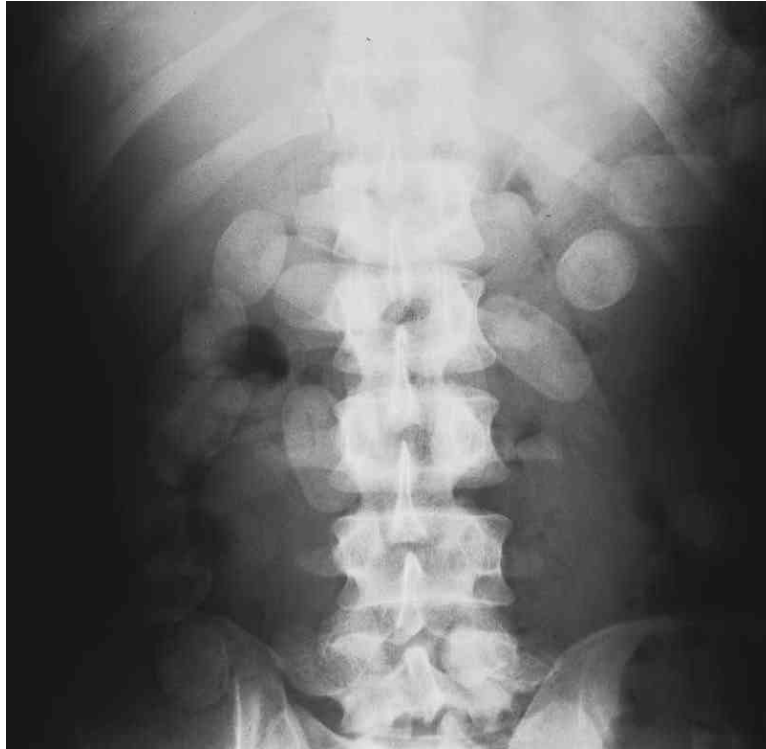

The image above is an abdominal radiograph of a young woman recently apprehended in Bermuda and suspected of being a drug courier. The standard investigation of smugglers suspected of drug ingestion is a plain radiograph, as the air trapped in the receptacles (often condoms) gives a distinct appearance as shown in the figure above. Retrieval of the drugs is a less appealing procedure!